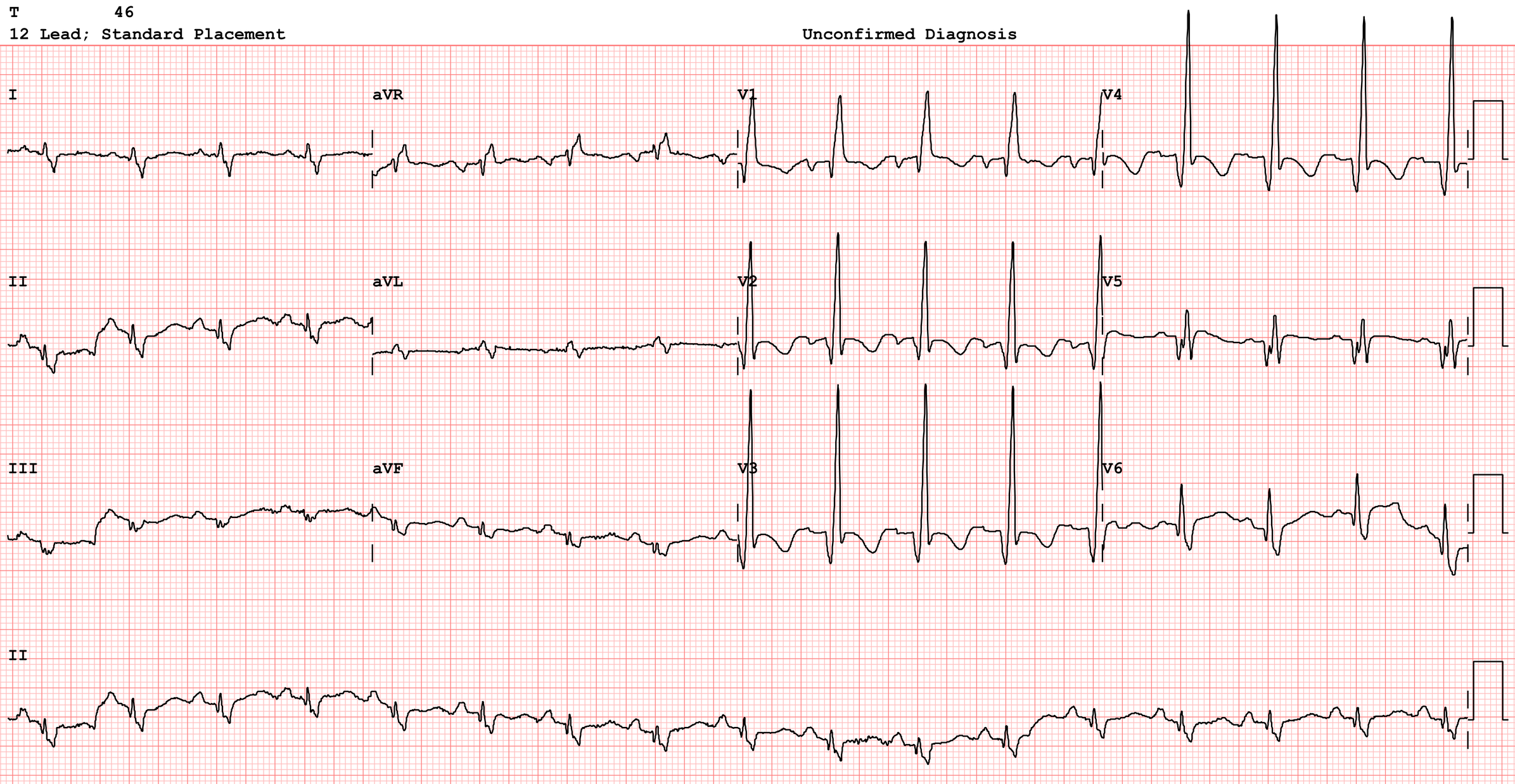
PENDLI MALLAIAH 12/11/2022 13:31:05

72 Years Male SRINIVASA HEART CENTRE,HNK,WGL.

Rate	100	. SINUS TACHYCARDIA.....rate> 99
RR	600	. PROBABLE LEFT ATRIAL ENLARGEMENT.....P >50mS, <-0.10mV V1
PR	167	. RIGHT BUNDLE BRANCH BLOCK.....QRSd>120, terminal axis(90,270)
QRSD	142	. ANTEROLATERAL INFARCT, AGE INDETERMINATE.....Q >35mS, flat/neg T, V3-V6,I,aVL
QT	424	. BASELINE WANDER IN LEAD(S) II,III,aVF
QTcB	547	
QTcF	503	
--AXIS--		
P	71	
QRS	-134	
T	46	

- ABNORMAL ECG -

12 Lead; Standard Placement Unconfirmed Diagnosis



Device: Speed: 25 mm/sec Limb: 10 mm/mV Chest: 10.0 mm/mV F 60~ 0.15-150 Hz 100B CL P?